



KCON
Birthing Center

Patient Name: Cora Denny
 Patient No.: 321008
 LMP: 21 wks ago
 GA by LMP: 19w 4d
 GA by First Study:
 GA by Today's US: 20w 1d
 History/Indications Anatomy

Study Date:
 Referring MD: Carol List, CNM
 Sonographer: Leslie Miller, RDMS
 DOB, Age: 42
 Pregnancies:
 GA Selected: 20w1d (Sonographic)
 EDD: 19w6d from now

CLINICAL SUMMARY

Type of Gestation: Singleton
 Intrauterine pregnancy in vertex presentation.
 Fetal size is appropriate for gestational age by weight.

Fetal growth:

Consistent with normal fetal growth

Fetal motion and organs seen:

- A fetal bladder was observed
- A fetal stomach was observed
- A four chamber cardiac view was observed

Fetal abnormalities observed:

- Fetal gender: Male
- Placental location: Complete Previa.
- Placental maturity was Grade II.
- Amniotic fluid volume is normal.
- The nuchal translucency was greater than 2.5 mm.
- There was not funnelling of the internal os.
- Uterus and adnexae: No abnormalities seen



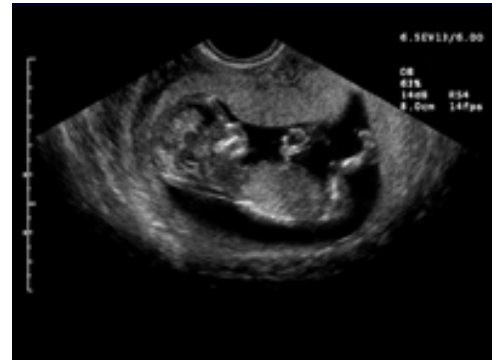

ANATOMY	Yes	No	Prev	ANATOMY	Yes	No	Prev
Regular Cardiac Rhythm	(X)	()	()	Thalamus	()	(X)	()
Body and Limb Movements	(X)	()	()	Nuchal Region	(X)	()	()
Breathing Movements	(X)	()	()	Cardiac Outflow Tracts:			
Lateral Ventricles	(X)	()	()	RVOT	(X)	()	()
Posterior Fossa	(X)	()	()	LVOT	(X)	()	()
Four Chamber Heart	(X)	()	()	Stomach on Left	(X)	()	()

Scan Quality: () Good (X) Satisfactory Limited by: _____